

Figure 1

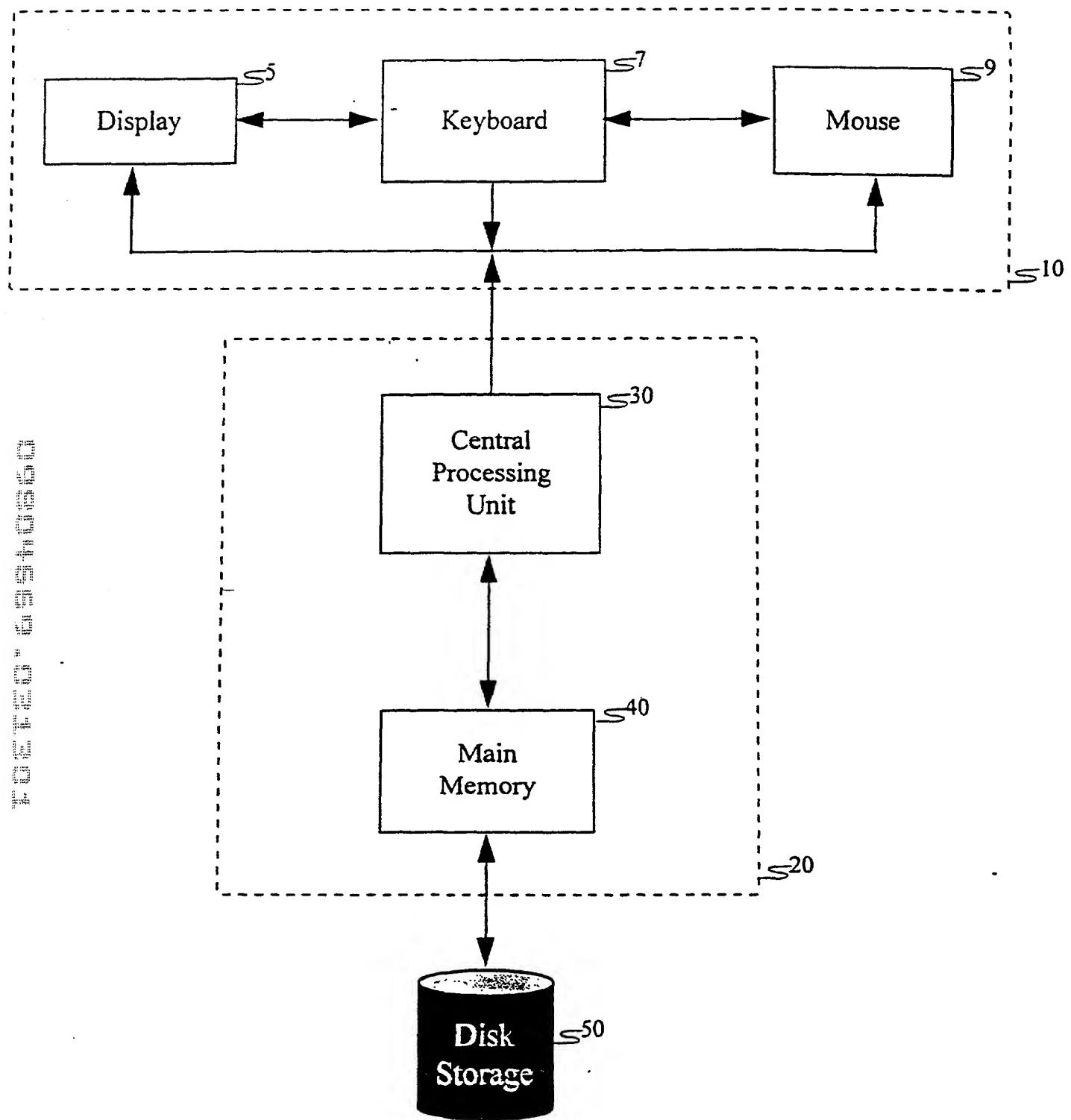

Figure 2

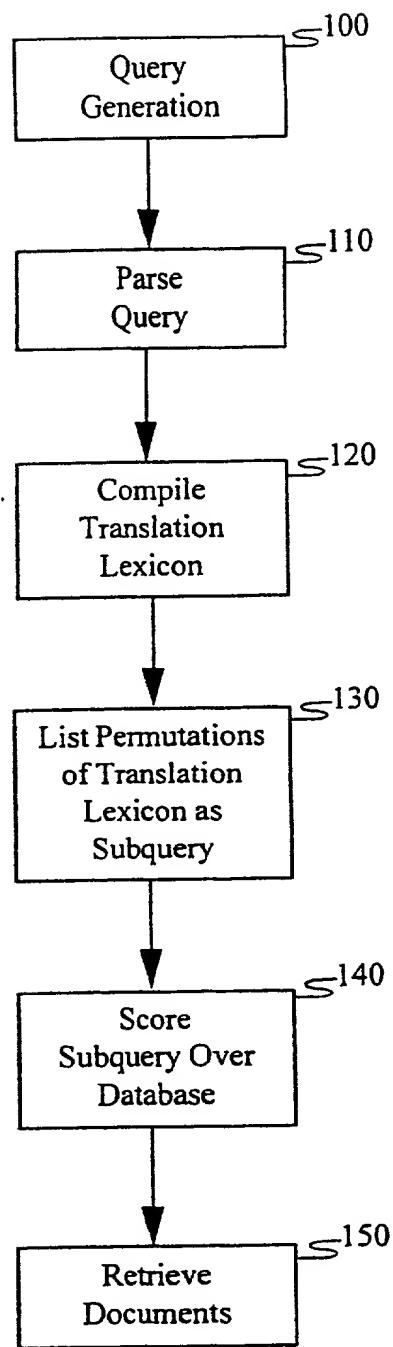

Figure 3

```
/*
# 1
\#
BW report #22:
\#
\!
-1 (pa view) () T
-1 (is) () V
-1 (compared) () V
-1 (to) () P
-1 (previous examination) () T
-1 (dated) () V
-1 (10 22 91) () X
\$

-1 (surgical clip) () T
-1 (are) () V
-1 (again) () A
-1 (seen) () V
-1 (along) () P
-1 (right mediastinum) () T
-1 (and) () C
-1 (right hilar region) () T
\$

-1 (are) () V
-1 (new surgical clip) () T
-1 (in) () P
-1 (distribution) () T
-1 (of) () P
-1 (circumflex artery) () T
-1 (as well as) () C
-1 (4 intact sternotomy wire) () T
\$

-1 (is) () V
-1 (persistent increased right paramediastinal opacity) () T
-1 (possibly) () A
-1 (related) () V
-1 (to) () P
-1 (previous radiation therapy) () T
\$

-1 (new plate like opacity) () T
-1 (are) () V
-1 (seen) () V
```

Figure 4

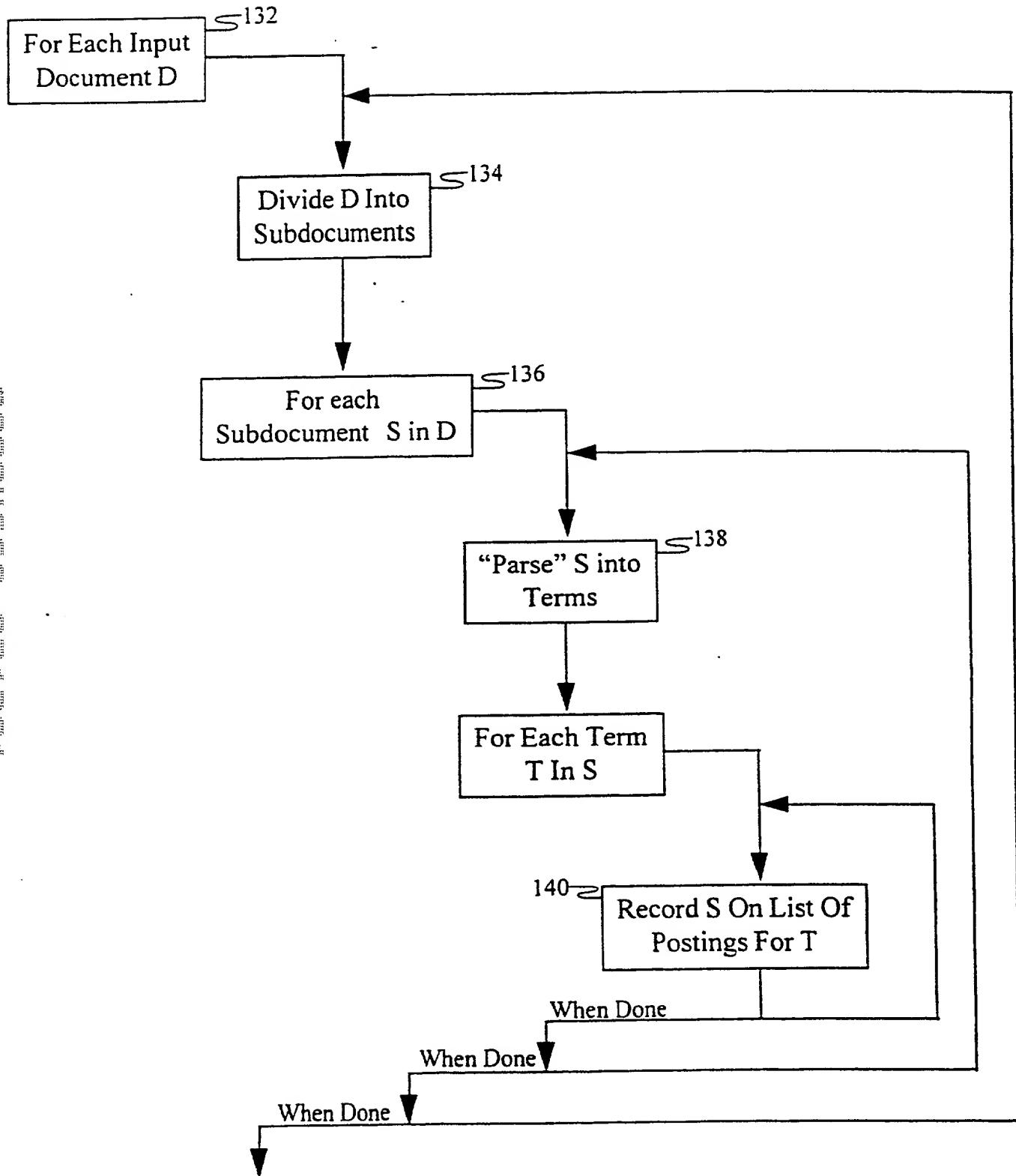

Figure 5

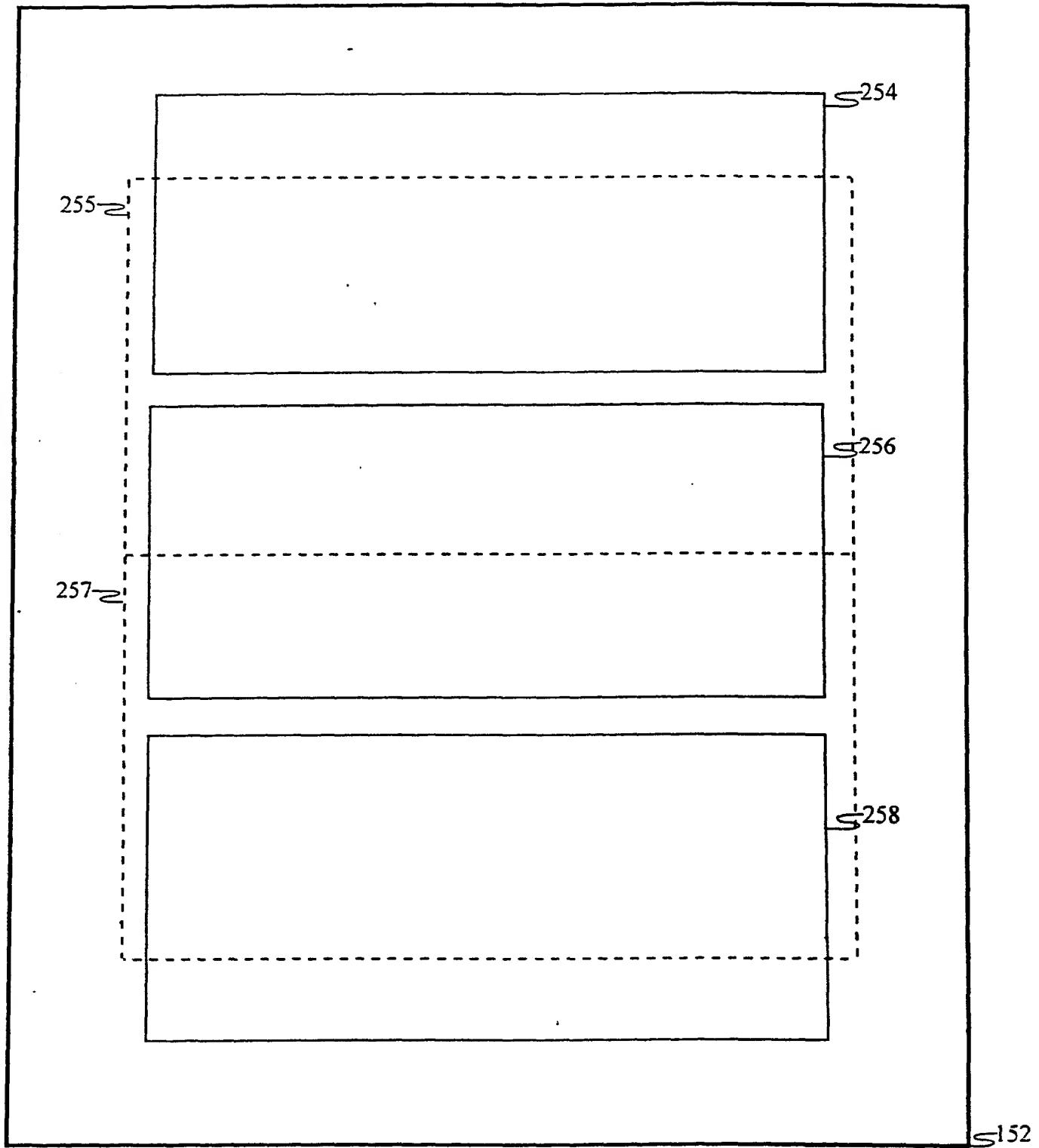

Figure 6

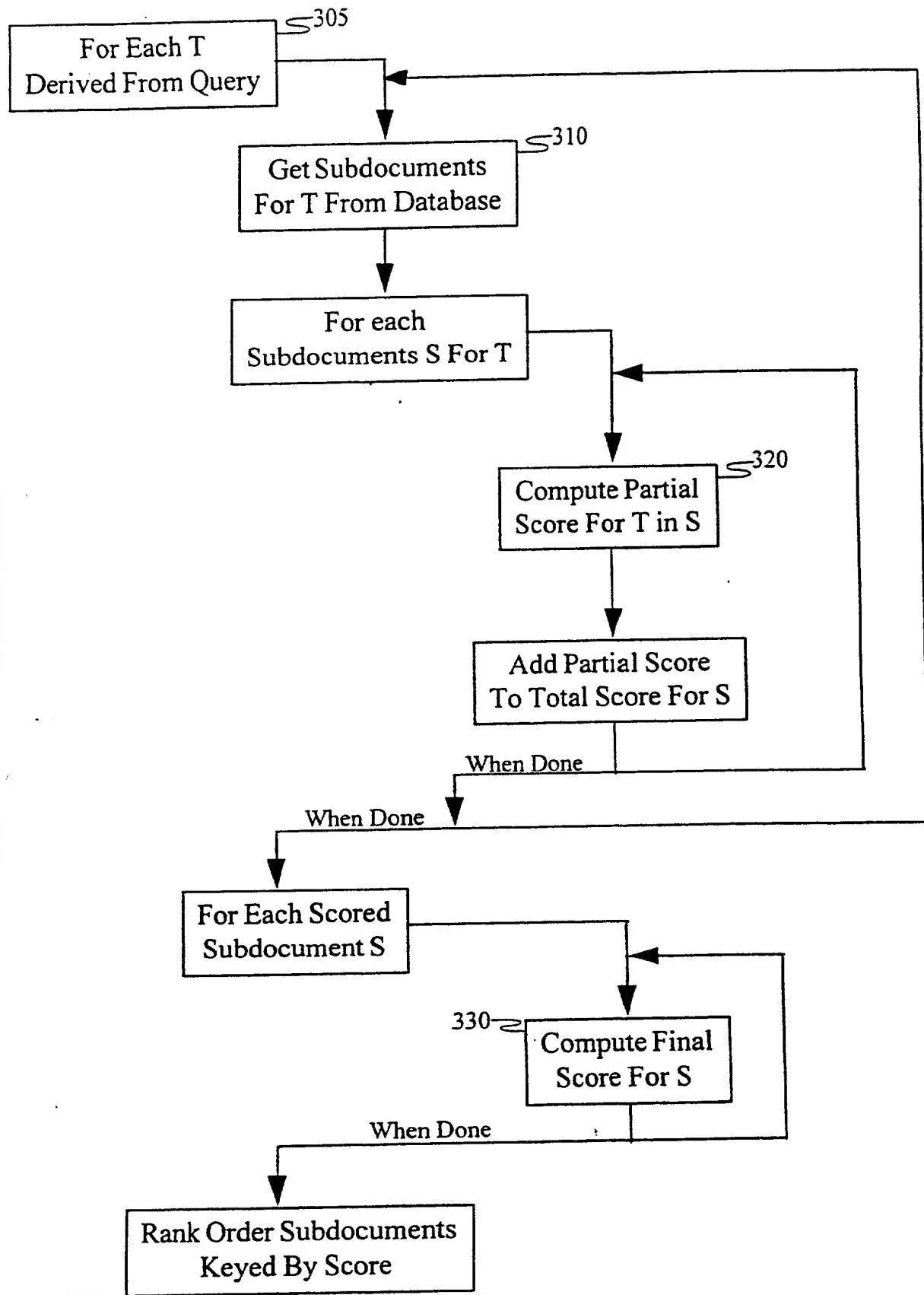

Figure 7

